

Helicoll Testimonial

"I'm excited to share a recent success story of one of my patients who avoided amputation of his left

As an expert in wound care, I've used various advanced skin substitutes for my patients, but the recent use of collagen type I grafts called Helicoll Collagen

My patient, a >90-year-old, had a small Achilles tendon exposed wound with mild signs of infection that turned into a disaster last Nov.

Even with his normal arterial Duplex exam, I consulted to vascular team for further evaluation which turned into significantly improved with blood perfusion to increase the chance of wound healing.

Despite repeated wound infections, multiple surgical debridements, and admission for treating MRSA infection, the patient finally started to heal after went thru total of 5x surgical debridement in OR(admission to hospital), Xcell powder, wound vac, Rehabilitation, PICC line -> About 3 months duration total.

I'm thrilled to say that the patient and his family are very happy and grateful that he does not need to lose his limb anymore.

Last photo shows how collagen grafts applied to wound bases and personally, Helicoll Collagen has been instrumental in healing many different kinds of wounds and I am quite satisfied with current result.

I will update more photos once he completely heals "



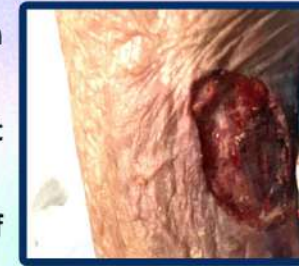

Ulcer 1 – Before Helicoll



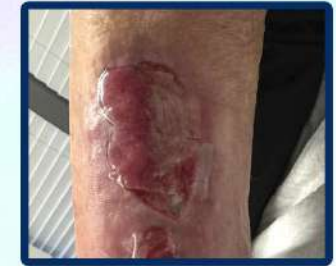

Ulcer 1 – After Helicoll



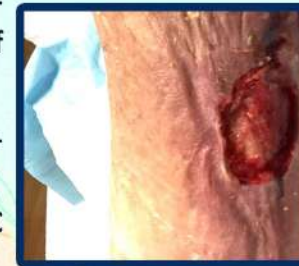

Ulcer 2 – Before Helicoll



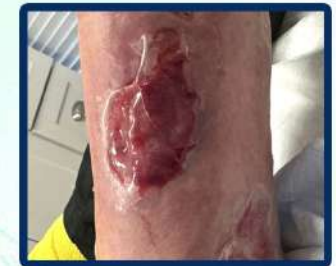

Ulcer 2 – After Helicoll



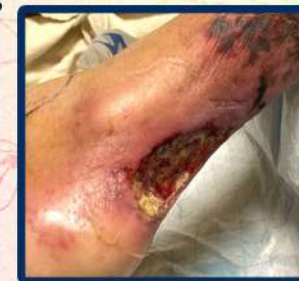

Ulcer 3 – Before Helicoll



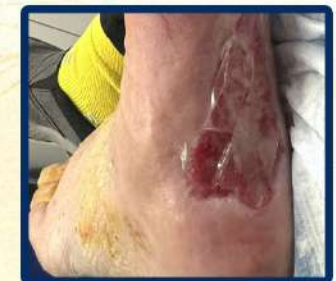

Ulcer 3 – After Helicoll

Dr. Byunghee Kevin Kim, DPM, Podiatric Surgeon

Sacramento Foot & Ankle Center, Sacramento, CA & Sutter Roseville Medical Center, Roseville, CA